https://doi.org/10.1186/s12880-020-00436-9

Cao et al. BMC Medical Imaging

Open Access

The independent indicators for differentiating renal cell carcinoma from renal angiomyolipoma by contrastenhanced ultrasound

(2020) 20:32



Hongli Cao^{1,2†}, Liang Fang^{1,2†}, Lin Chen^{1,2*}, Jia Zhan^{1,2}, Xuehong Diao^{1,2}, Yingchun Liu^{1,2}, Chen Lu^{2,3}, Zhengwang Zhang^{2,4} and Yue Chen^{1,2}

Abstract

Background: The value of contrast-enhanced ultrasound (CEUS) in differentiating between renal cell carcinoma (RCC) and angiomyolipoma (AML) was analyzed. The purpose of this study was to identify the independent indicators of CEUS for predicting RCC.

Methods: A total of 172 renal tumors (150 RCCs, 22 AMLs) in 165 patients underwent conventional ultrasound (CUS) and CEUS examinations before radical or partial nephrectomy, and the features on CUS and CEUS were analyzed.

Results: There were significant differences in echogenicity, blood flow signals in color Doppler flow imaging (CDFI), peak intensity, homogeneity of enhancement, wash in, wash out, and perilesional rim-like enhancement between RCC and AML (P < 0.05 for all). Multivariate analysis indicated that perilesional rim-like enhancement (P = 0.035, odds ratio [OR] = 9.907, 95% confidence interval [CI]: 1.169–83.971) and fast wash out (P = 0.001, OR = 9.755, 95%[CI]: 2.497–38.115) were independent indicators for predicting RCC. The area under the receiver operating characteristic (ROC) curve (AUC) for perilesional rim-like enhancement was 0.838 (95% CI: 0.774–0.890) with 76.7% sensitivity and 90.9% specificity, while the AUC of fast wash out was 0.833 (95% CI:0.768–0.885) with 74.7% sensitivity and 81.8% specificity.

Conclusions: This study indicated that CEUS has value in differentiating RCC and AML. Present perilesional rim-like enhancement and fast wash out may be important indicators for predicting RCC.

Keywords: Renal cell carcinoma, Angiomyolipoma, Contrast-enhanced ultrasound, Ultrasonography

Background

Renal cell carcinoma (RCC) originates from the renal tubular epithelium and is one of the most lethal urological malignancies [1, 2]. Its incidence has been increasing year by year, and runs up to 3% of malignant tumors in human beings [3]. Renal angiomyolipoma

²Shanghai Key Laboratory of Clinical Geriatric Medicine, Shanghai, China Full list of author information is available at the end of the article



(AML), comprising 2.0–6.4% of all renal tumors, is the most common benign mesenchymal neoplasm of the renal [4, 5]. Imaging is the main differentiating method for the both above. Up to now, the commonly used imaging diagnostic methods include conventional ultrasound (CUS), computed-tomography (CT), magnetic resonance imaging (MRI), and so on. However, both CT and MRI have disadvantages of high cost, ionizing radiation, and adverse reactions induced by iodine contrast agents or gadolinium contrast agents [6]. Though CUS is non-ionizing, non-invasive, readily available and

© The Author(s). 2020 **Open Access** This article is licensed under a Creative Commons Attribution 4.0 International License, which permits use, sharing, adaptation, distribution and reproduction in any medium or format, as long as you give appropriate credit to the original author(s) and the source, provide a link to the Creative Commons licence, and indicate if changes were made. The images or other third party material in this article are included in the article's Creative Commons licence, unless indicated otherwise in a credit line to the material. If material is not included in the article's Creative Commons licence and your intended use is not permitted by statutory regulation or exceeds the permitted use, you will need to obtain permission directly from the copyright holder. To view a copy of this licence, visit http://creativecommons.org/licenses/by/4.0/. The Creative Commons Public Domain Dedication waiver (http://creativecommons.org/publicdomain/zero/1.0/) applies to the data made available in this article, unless otherwise stated in a credit line to the data.

^{*} Correspondence: cl_point@126.com

⁺Hongli Cao and Liang Fang contributed equally to this work.

¹Department of Ultrasound, Huadong Hospital, Fudan University, 211 West Yan'an Road, Shanghai, China

inexpensive, it is limited in attempting to differentiate RCC from AML [7].

Therefore, a safe and accurate imaging method is needed for differential diagnosing RCC from AML, and microbubble-based contrast-enhanced ultrasound (CEUS) has garnered increasing attention in this field. CEUS has unique advantages with non-ionizing, real-time imaging, and rare and mild adverse reactions induced by contrast agents [8]. The previous studies [9, 10] have reported that CEUS might have a good ability to assess renal masses, but the CEUS characteristics of RCC are still controversial. Xu et al. [11] found that heterogeneous enhancement was a major CEUS characteristic regardless of the subtype of RCC. However, the results of Jiang et al. [12] and Xue et al. [13] showed that for tumors \leq 3 cm, homogeneous enhancement was more frequently seen on CEUS, regardless of the subtype enhancement.

Thus, the present study aimed at analyzing the diagnostic performance of CEUS in differentiating between RCC and AML proved pathologically, and identifying the independent indicators of CEUS for predicting RCC.

Methods

Patients

This was a single-institution retrospective study. This study was approved by the Review Board of Huadong Hospital, and written informed consent was obtained from all patients. Between August 2012 and January 2019, 165 patients with 172 renal masses were recruited for the study, included 145 patients (117 males and 33 females, age range 25–86 years, mean age 61.2 ± 12.4 years) with 150 RCCs and 20 patients (5 males and 17 females, age range 22–75 years, mean age 55.7 ± 16.0 years) with 22 AMLs. Inclusion criteria were as follows: 1) patients underwent CUS and CEUS before radical or partial nephrectomy; 2) renal tumor pathologically confirmed as RCC or AML; 3) sufficient normal renal tissue around mass; and 4) patient had not undergone any invasive treatments before CUS and CEUS. Exclusion criteria were 1) pure cystic mass; 2) the video clips of CEUS were incomplete; and 3) a history of cardiac failure or respiratory disorders.

CUS and CEUS examination

Both CUS and CEUS were performed by a single radiologist (C.L.) with 17 years of experience in abdominal US and 13 years in CEUS at our institution. The examinations were performed using an ultrasound scanner (4C1 probe, 3–5 MHz, mechanical index < 0.10, Aplio500, Toshiba Medical Systems, Otawara, Japan). Initial CUS was conducted to obtain the position, shape, echogenicity, size, margins, homogeneity, and orientation of the tumor. Then color Doppler flow imaging (CDFI) was used to assess the blood flow of the tumor. Subsequently, optimal section containing both renal lesion and normal adjacent parenchyma was selected, and the ultrasound scanner was switched to CEUS mode. The US contrast agent of SonoVue (Bracco, Milan, Italy), a sulfur hexafluoride (SF6) microbubble stabilized by phospholipids, was used in this study. The freeze-dried powder of SonoVue was shaken with 5.0 ml of normal saline into suspension. According to the weight, height, and age of the patients, a dose of 1.6-2.4 ml of this suspension was individually administered into the antecubital vein in a bolus fashion, followed by a flush of 5.0 ml saline. At the time of contrast agent injection, the keys of the timer and video recorder were pressed simultaneously. Maintain slow shallow breath was required for all patients, and each dynamic contrast image was observed at least 3 min. If a tumor was incompletely assessed, a second injection was repeated 15 min after the first injection. The single images and video clips of CUS and CEUS were stored in the local hard disk for subsequent analysis.

Imaging interpretation and data evaluation

The images and video clips saved on the local hard disk were independently reviewed in random by two radiologists (D.X.H. and Z.J.), both blinded to the pathological results. Both radiologists had more than 10 years of experience in urinary US and 8 years in reading CEUS images. The CUS characteristics included the mass position, shape, echogenicity, size, margins, homogeneity, orientation, and color flow signals. Referring to the normal renal cortex adjacent to renal mass, the enhancement characteristics of renal mass were analyzed. The CEUS features included the enhancement intensity at peak time, the homogeneity of enhancement, the perilesional rim-like enhancement and the "wash in" and "wash out" mode. The enhancement intensity at peak time was described into hyper-, iso-, and hypoenhancement. The homogeneity at peak enhancement was classified into homogeneous and heterogeneous. The homogeneous was defined as a renal mass with uniform enhancement, and the heterogeneous was defined as a renal mass with inconsistent enhancement. The perilesional rim-like enhancement, more distinct in the late phase of enhancement, was classified as present or absent. Both the "wash in" and "wash out" of renal masses contrast enhancement were classified as fast, synchronous, or slow. The value of these features was calculated and analyzed to differentiate the diagnosis between RCC and AML. If conclusions of the two radiologists were different, they consulted with a third reviewer to reach a final conclusion by discussions.

Statistical analysis

Continuous variables were expressed as mean \pm standard deviation (SD), and discrete variables as numbers and

percentages. The Shapiro-Wilk W test was used to determine whether data was normally distributed, and the F test determine whether the variables had homogeneity of variance. Differences between RCC and AML were analyzed using Independent-Sample t test and Mann-Whitney U test for continuous variables, and Pearson's chi-square test and Fisher's exact tests for discrete variables. The variables that showed strong performance in basic statistics were subjected to the multivariate logistic regression analysis for predicting RCC. We calculated odds ratio (OR), 95% confidence intervals (CIs), and P value. Those variables with significant and independent influence were isolated and used to fit the receiver operating characteristic (ROC) curve determining the area under the ROC curve (AUC). We determined the optimal cut-off values for the represented indices that showed the highest AUC. The corresponding sensitivity, specificity, and AUC were calculated with 95% CIs. Statistical analysis was performed by using IBM SPSS Statistics version 22.0 for Windows (IBM Corp., Armonk, NY, USA) and MedCalc Statistics version 15.2. A P value < 0.05 was considered statistically significant.

Results

Characteristics of the enrolled patients

A pathologic diagnosis was obtained for all masses via a laparoscopic or open radical or partial nephrectomy. One single mass was detected in 142 patients with RCCs and 16 patients with AMLs, and two masses were detected in the remaining 7 patients. Of the patients with two nodules, 2 had AML in each kidney, 2 had RCC in each kidney, 1had RCC in the left kidney, 1had RCC and AML in the left kidney, and 1had AML in the left kidney and RCC in the right kidney. Thus, a total of 165 patients with172 renal masses were recruited, 150 (87.2%) were RCCs and 22 (12.8%) were AMLs. The RCCs were clear cell carcinoma (129, 86.0%), papillary carcinoma

Table 1	Patient	clinical	characteristics
---------	---------	----------	-----------------

(11, 7.3%), chromophobe carcinoma (10, 6.7%), respectively. Though age distribution, tumor location, and surgical method were not significantly different between RCCs and AMLs, more percentage of patients with RCC were male than that with AML (P = 0.000) (Table 1).

CUS characteristics of renal masses

The diameter of RCCs (mean, 40.4 ± 22.1 mm; range, 7-130 mm) and AMLs (mean, 34.7 ± 22.2 cm; range, 9-80 mm) made no significant difference (P = 0.258) (Table 2). There were also no significant differences in terms of shape, margin, orientation, and homogeneity between RCCs and AMLs. Significant differences existed in echogenicity and CDFI pattern.

CEUS characteristics of renal masses

CEUS characteristics of renal masses are listed in Table 3. All the indices (peak intensity, homogeneity, wash in, wash out, and perilesional rim-like enhancement) are significantly different between RCCs and AMLs (P < 0.05 for all).

The independent indicators correlated with RCCs

Multivariate analysis was used to identify the potential indicators of RCCs. The results showed that perilesional rim-like enhancement and fast wash out were independent indicators correlated with RCCs (Table 4). Figure 1 shows the ROC curves of perilesional rim-like enhancement and fast wash out correlated with RCCs. The AUC of perilesional rim-like enhancement was 0.838 (95% CI: 0.774–0.890) with 76.7% sensitivity and 90.9% specificity, while the AUC of fast wash out was 0.833 (95% CI: 0.768–0.885) with 74.7% sensitivity and 81.8% specificity (Table 5).

Characteristics	Description	AML(n = 22)	RCC(<i>n</i> = 150)	x^2 / t	P-value
Gender	Male	5(22.7)	117(78.0)	28.427	0.000 ^b
	Female	17(77.3)	33(22.0)		
Age	mean \pm SD (years)	55.7 ± 16.0	61.2 ± 12.4	1.846	0.067 ^a
Laterality	Left kidney	12(54.5)	79(52.7)	0.027	0.869 ^b
	Right kidney	10(45.5)	71(47.3)		
Tumor location	Upper pole	9(40.9)	45(30.0)	1.403	0.496 ^b
	Middle part	5(22.7)	50(33.3)		
	Lower pole	8(36.4)	55(36.7)		
Surgical methods	RN	12(54.5)	111(74.0)	3.564	0.059 ^b
	Nephron-sparing PN	10(45.5)	39(26.0)		

AML angiomyolipoma, RCC renal cell carcinoma, RN Radical nephrectomy, PN partial nephrectomy, Values are presented as the number (%), ^aIndependent-Sample t-test and Mann-Whitney U test, ^bPearson's Chi square test

Table 2 CUS characteristics of renal masses

Characteristics	Description	AML(n = 22)	RCC(<i>n</i> = 150)	x^2 / t	P-value
Size	mean ± SD (mm)	34.7 ± 22.2	40.4 ± 22.1	1.136	0.258 ^a
Shape	Round/Oval	20(90.9)	121(80.7)	0.757	0.384 ^c
	Irregular	2(9.1)	29(19.3)		
Margins	Well defined	21(95.5)	114(76.0)	3.226	0.072 ^c
	Poorly defined	1(4.5)	36(24.0)		
Orientation	Outward from the renal capsule	18(81.8)	101(67.3)	1.888	0.169 ^b
	Inward at the renal parenchyma	4(18.2)	49(32.7)		
Echogenicity	Hyper-echoic	17(77.3)	23(15.3)	33.153	0.000 ^b
	lso-echoic	1(4.5)	28(18.7)		
	Hypo-echoic	4(18.2)	99(66.0)		
Homogeneity	Homogeneous	17(77.3)	97(64.7)	1.364	0.243 ^b
	Heterogeneous	5(22.7)	53(35.3)		
Blood flow signals in CDFI	Abundant inside	1(4.5)	25(16.7)	25.451	0.000 ^d
	Inside and perilesional	0(0)	37(24.7)		
	Perilesional	0(0)	29(19.3)		
	Slight inside	5(22.7)	10(6.7)		
	Without	16(72.7)	49(32.7)		

AML angiomyolipoma, RCC renal cell carcinoma, CDFI color Doppler flow imaging; Values are presented as the number (%); ^aIndependent-Sample t-test and Mann-Whitney U test; ^bPearson's Chi square test; ^cContinuous Correction Chi square; ^dFisher's exact test

Discussions

RCC, the most common renal malignancy, is characterized by numerous thin-walled blood vessels with rich blood flow, and common findings include intra-tumoral necrosis, hemorrhage, and calcification [14]. AML, the most common renal benign neoplasm, contains varying proportion of thick-walled blood vessels, smooth muscle, and fat tissue [4]. Most AMLs need only active surveillance rather than invasive treatment, but for RCC, especially for clear cell RCC, surgical resection is the preferred therapy [15, 16]. Therefore, it is important to differentiate them for the prognostic evaluation and clinical treatment decision.

Compared to CT and MRI, CUS is usually the preferred choice for detecting renal lesions because it is readily available, inexpensive, noninvasive, non-ionizing, and provides images in real time [17]. However, it has limited use when attempting to differentiate between

Table 3 CEUS characteristics of renal masses

Characteristics	Description	AML(n-22)	RCC(n = 150)	x ²	P-value
Enhancement intensity	Hyper-enhancement	4(18.2)	112(74.7)	27.175	0.000 ^b
	lso-enhancement	10(45.5)	17(11.3)		
	Hypo-enhancement	8(36.4)	21(14.0)		
Homogeneity	Homogeneous	17(77.3)	72(48.0)	6.584	0.010 ^a
	Heterogeneous	5(22.7)	78(52.0)		
Wash in	Fast	2(9.1)	73(48.7)	17.642	0.000 ^a
	Synchronous	11(50.0)	59(39.3)		
	Slow	9(40.9)	18(12.0)		
Wash out	Fast	1(4.5)	84(56.0)	34.841	0.000 ^a
	Synchronous	2(9.1)	30(20.0)		
	Slow	19(86.4)	36(24.0)		
perilesional rim-like enhancement	Present	2(9.1)	115(76.7)	40.279	0.000 ^a
	Absent	20(90.9)	35(23.3)		

AML angiomyolipoma, RCC renal cell carcinoma; Values are presented as the number (%); aPearson's Chi square test; ^bFisher's exact test

· · · · · · · · · · · · · · · · · · ·		5		
Characteristics	В	SE	OR(95%Cls)	<i>P</i> -value
Echogenicity	0.949	0.535	2.583(0.905–7.369)	0.076
Blood flow signals in CDFI	0.498	0.463	1.645(0.663–4.078)	0.283
Enhancement intensity	0.194	0.798	1.214(0.254–5.802)	0.808
Homogeneity	0.475	1.035	1.608(0.211-12.233)	0.646
Wash in	1.433	0.883	4.191(0.742-23.669)	0.105
Wash out	2.278	0.695	9.755(2.497–38.115)	0.001
perilesional rim-like enhancement	2.293	1.090	9.907(1.169–83.971)	0.035

Table 4 Multivariate analysis with variable selection for predicting RCCs

RCC renal cell carcinoma, B regression coefficient, SE standard error; OR (95%Cls) odds ratio (95% confidence intervals)

RCC and AML because of its lower accuracy in the characterization of some renal masses [7]. To the extent known, hypoechoic renal masses are mostly considered to be malignant while hyperechoic and iso-echoic renal masses are often referred to as benign. The current study showed that, among all the characteristics on CUS, there was significantly different in term of echogenicity between RCC and AML (P = 0.000). However, hyperechoic RCCs were noted in 23 masses (15.3%) and iso-echoic RCCs were noted in 28 masses (18.7%). Four AMLs (18.2%) were hypoechoic and one (4.5%) was isoechoic on CUS in this study. Therefore, CUS had limited ability to distinguish between RCC and AML. As for CDFI, RCC differed from AML with respect to blood flow signals (p = 0.000). However, there were 16(72.7%) AMLs and 49(32.7%) RCCs without blood flow signals in the study. Due to overlap in imaging features between some cases of AML and RCC, additional imaging to further characterize renal lesions is recommended.

The previous studies have reported that CEUS imaging technology, without severe risk or discomfort, has a

good ability to assess renal lesions [18–20], but the CEUS characteristics of RCC are still controversial. Thus, the present study aimed at analyzing the diagnostic performance of CEUS in differentiating between RCC and AML proved pathologically. And our study showed that perilesional rim-like enhancement and fast wash out were independent indicators correlated with RCC.

The perilesional rim-like enhancement around the tumor was considered to represent the presence of a pseudocapsule (Fig. 2). It results from tumor growth producing compression, ischemia, and necrosis of adjacent normal parenchyma, with subsequent deposition of fibrous tissue [16, 21]. In our study, a pseudocapsule was observed on the histologic examination. And in this study, CEUS showed that more percentage of perilesional rim-like enhancement was observed in RCC than in AML (p = 0.000). The perilesional rim-like enhancement was observed in 76.7% (115/150) of RCCs, which was similar to the figures reported by Xu et al. [11] and Van et al. [22]. The presence of perilesional rim-like enhancement was regarded as an important predictor of

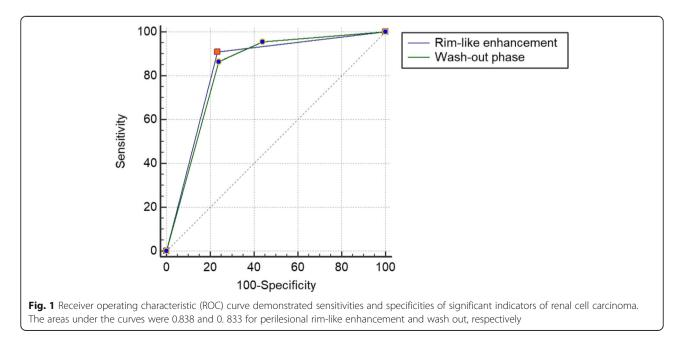

 Table 5 ROC analyses of the independent variables for predicting RCCs

Wash out	Fast	74.7	81.8	0.833(0.768–0.885)	
Perilesional rim-like enhancement	Present	76.7	90.9	0.838(0.774–0.890)	
Variables	Cut-off value	Sensitivity (%)	Specificity (%)	AUC (95%CIs)	

RCC renal cell carcinoma, AUC area under the curve, 95% Cls 95% confidence intervals

RCC. Additionlly, the current study found that 2(9.1%) AMLs presented with incomplete rim-like enhancement. This might be related to the distribution of blood vessels in AML.

The wash out would be possible in arteriovenous fistulas or in normal physiological reflux through the renal vein [23]. Compared with the normal renal parenchyma, RCCs often exhibit fast wash out, while AMLs more often show slow wash out [24]. Xue et al. [13] assessed the difference of enhancement patterns among the three RCC subtypes with CEUS, their results demonstrated that most RCCs were fast wash out with the percentage of 47.5(95/200), 89.7(52/58), 76.5(39/51) for clear cell RCCs, papillary RCCs, chromophobe RCCs, respectively. Our results showed that 56.0% (84/150) RCCs exhibited fast wash out. This may be related to the proportion of RCC subtypes included in this study. Sun et al. [25] reported that 26%(5/19) of AMLs exhibited fast wash out, while, 74% lesions were confirmed by two enhanced imaging examinations including CEUS and CT/MRI. In our study, all the lesions were diagnosed via surgical pathology and only 4.5% (1/22) of AMLs exhibited fast wash out.

Heterogeneous enhancement on CEUS correlated with the existence of hemorrhage, necrosis and cystic change [26]. Though, RCCs were manifested mostly as heterogeneous enhancement as a result of the rapid growth of the tumor and proneness to ischemic necrosis, heterogeneous enhancement was not the independent indicators for predicting RCCs in our study. This may be related to the size of the tumors included in this study. Moreover, Jiang et al. [12], Xue et al. [13] and Xu et al. [27] analyzed the CEUS characteristics of RCC in relation to tumor size. Their studies showed that heterogeneous enhancement was mainly seen in tumors>3 cm (72.9-91%), compared to 28.2–55% in tumors≤3 cm. This might because that the small tumors grow slowly and rarely have necrosis change. Though most AMLs are discovered incidentally, some AMLs can present with spontaneous hemorrhage, particularly in masses larger

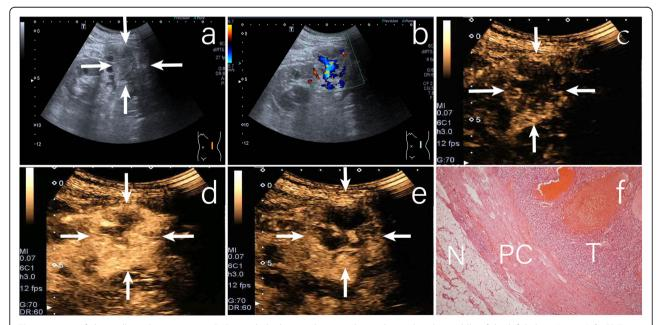

Fig. 2 A case of clear cell renal carcinoma. **a** CUS revealed a hypo-echoic renal mass located in the middle of the left kidney (arrows); **b** CDFI revealed rich blood flow signals in the tumor; **c** CEUS imaging in the early phase showed fast wash in at the region of the tumor. Peritumoral rim-like enhancement was observed (arrows); **d** CEUS imaging at peak enhancement revealed heterogeneous hyperenhancement (arrows); **e** CEUS imaging in the region of the tumor (arrows); **f** Photomicrograph showed tumor pseudocapsule (PC) of compressed renal parenchyma and fibrous tissue between tumor (T) and normal kidney (N). (hematoxylin and eosin stain, original magnification 100x)

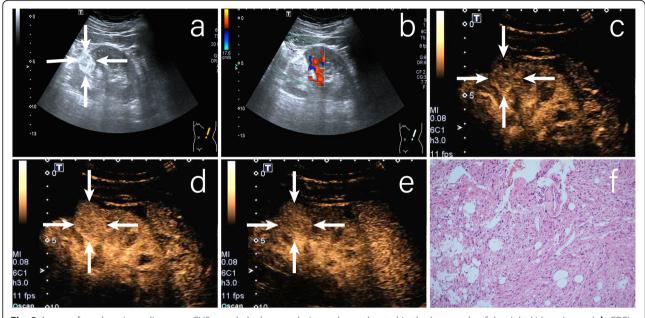

Fig. 3 A case of renal angiomyolipoma. **a** CUS revealed a hyper-echoic renal mass located in the lower pole of the right kidney (arrows); **b** CDFI revealed that there was no blood flow signal in the tumor; **c** CEUS imaging in the early phase showed slow wash in at the region of the tumor (arrows); **d** CEUS imaging at peak enhancement revealed homogeneous hypo-enhancement (arrows); **e** CEUS imaging in the late phase showed slow wash out in the region of the tumor (arrows); **f** Photomicrograph showed renal angiomyolipoma which contains varying proportion of thick-walled blood vessels, smooth muscle, and fat tissue. (hematoxylin and eosin stain, original magnification 100x)

than 4 cm [28]. Moreover, Lu et al. [29] reported that 17.6% (6/34) AMLs showed heterogeneous enhancement. In this study, 22.7% (5/22) AMLs showed heterogeneous enhancement (Fig. 3), and all the masses were larger than 4 cm.

The main limitation of our study is the relatively small number of AMLs (n = 22) cases, so the possibility of selection bias should be considered. Prospective studies with larger numbers of AMLs patients are required to validate our results. An additional limitation is that we restricted our analysis to RCCs and AMLs, without considering its subtypes, other benign tumors, or other malignant tumors. Further studies should be performed for the differentiation of all the above. A further limitation is that pathologic findings proven by surgical resection as an inclusive criterion exclude already characterized nonsurgical masses, such as small typical AMLs.

Conclusion

Our findings suggest that CEUS imaging features including wash out and perilesional rim-like enhancement may be important indicators for predicting RCCs. These imaging features may help differentiate RCCs for the prognostic evaluation and clinical treatment decision.

Abbreviations

AML: Angiomyolipoma; AUC: Area under the curve; B: Regression coefficient; CDFI: Color Doppler flow imaging; CEUS: Contrast-enhanced ultrasound; CI: Confidence interval; CUS: Conventional ultrasound; OR: Odds ratio; PN: Partial nephrectomy; RCC: Renal cell carcinoma; RN: Radical nephrectomy; ROC: Receiver operating characteristic; SE: Standard error

Acknowledgements Not applicable.

Authors' contributions

HC, LC and YC conceived and designed the study. LC performed the examination. JZ and XD performed analysis of images. ZZ was the main surgeon. CL performed analysis of pathology. HC and YL collected patient data. HC and LF analyzed the data and wrote the paper. LC was in charge of the final version. All authors reviewed and approved the final manuscript for publication.

Funding

This work was supported by funds from Shanghai Municipal Health and Family Planning Commission of China (201640285).

Availability of data and materials

Data is available upon request from the corresponding author.

Ethics approval and consent to participate

This single-institution retrospective study was approved by the ethical committee of Huadong hospital, and written informed consent was obtained from all patients.

Consent for publication Not applicable.

Competing interests

The authors declare that they have no competing interests.

Author details

¹Department of Ultrasound, Huadong Hospital, Fudan University, 211 West Yan'an Road, Shanghai, China. ²Shanghai Key Laboratory of Clinical Geriatric Medicine, Shanghai, China. ³Department of Pathology, Huadong Hospital, Fudan University, Shanghai, China. ⁴Department of Urology, Huadong Hospital, Fudan University, Shanghai, China.

Received: 28 November 2019 Accepted: 24 March 2020 Published online: 30 March 2020

References

- Bray F, Ferlay J, Soerjomataram I, Siegel RL, Torre LA, Jemal A. Global cancer statistics 2018: GLOBOCAN estimates of incidence and mortality worldwide for 36 cancers in 185 countries. CA Cancer J Clin. 2018;68(6):394–424.
- Capitanio U, Bensalah K, Bex A, Boorjian SA, Bray F, Coleman J, et al. Epidemiology of renal cell carcinoma. Eur Urol. 2019;75(1):74–84.
- Chen XY, Lan M, Zhou Y, Chen WZ, Hu D, Liu JM, et al. Risk factors for bone metastasis from renal cell cancer. J Bone Oncol. 2017;9:29–33.
- Hartman DS, Goldman SM, Friedman AC, Davis CJ Jr, Madewell JE, Sherman JL. Angiomyolipoma: ultrasonic-pathologic correlation. Radiology. 1981; 139(2):451–8.
- Esheba GS, Esheba NS. Angiomyolipoma of the kidney: Clinicopathological and immunohistochemical study. J Egypt Natl Canc Inst. 2013;25(3):125–34.
- Chen L, Wang L, Diao X, Qian W, Fang L, Pang Y, et al. The diagnostic value of contrast-enhanced ultrasound in differentiating small renal carcinoma and angiomyolipoma. Biosci Trends. 2015;9(4):252–8.
- Oh TH, Lee YH, Seo IY. Diagnostic efficacy of contrast-enhanced ultrasound for small renal masses. Korean J Urol. 2014;55(9):587–92.
- Huang DY, Yusuf GT, Daneshi M, Husainy MA, Ramnarine R, Sellars ME, et al. Contrast-enhanced US – guided interventions: improving success rate and avoiding complications using US contrast agents. Radiographics. 2017;37(2): 652–64.
- Kasoji SK, Chang EH, Mullin LB, Chong WK, Rathmell WK, Dayton PA. A pilot clinical study in characterization of malignant renal-cell carcinoma subtype with contrast-enhanced ultrasound. Ultrason Imaging. 2017;39(2):126–36.
- Rübenthaler J, Paprottka K, Marcon J, Hameister E, Hoffmann K, Joiko N, et al. Comparison of magnetic resonance imaging (MRI) and contrastenhanced ultrasound (CEUS) in the evaluation of unclear solid renal lesions. Clin Hemorheol Microcirc. 2016;64(4):757–63.
- Xu ZF, Xu HX, Xie XY, Liu GJ, Zheng YL, Lu MD. Renal cell carcinoma and renal angiomyolipoma: differential diagnosis with real-time contrastenhanced ultrasonography. J Ultrasound Med. 2010;29(5):709–17.
- Jiang J, Chen Y, Zhou Y, Zhang H. Clear cell renal cell carcinoma: contrastenhanced ultrasound features relation to tumor size. Eur J Radiol. 2010;73(1): 162–7.
- Xue LY, Lu Q, Huang BJ, Li CX, Yan LX, Wang WP. Differentiation of subtypes of renal cell carcinoma with contrast-enhanced ultrasonography. Clin Hemorheol Microcirc. 2016;63(4):361–71.
- 14. Jh R. Renal cell carcinoma. Curr Opin Oncol. 1992;4(3):427-34.
- Markić D, Krpina K, Ahel J, Španjol J, Gršković A, Štifter S, et al. Different presentations of renal cell cancer on ultrasound and computerized tomography. Urologia. 2014;81(4):228–32.
- Yamashita Y, Honda S, Nishiharu T, Urata J, Takahashi M. Detection of pseudocapsule of renal cell carcinoma with MR imaging and CT. AJR Am J Roentgenol. 1996;166(5):1151–5.
- Siracusano S, Bertolotto M, Ciciliato S, Valentino M, Liguori G, Visalli F. The current role of contrast-enhanced ultrasound (CEUS) imaging in the evaluation of renal pathology. World J Urol. 2011;29(5):633–8.
- Klezl P, Kaspar M, Klecka J, Richterova R, Stanc O, Burgetova A, et al. The role of contrast-enhanced pulse inversion harmonic imaging (CEUS) and contrast-enhanced computed tomography (CECT) in the preoperative diagnosis of renal lesions. Urologe A. 2018;57(2):181–90.
- Ziegelmüller BK, Spek A, Szabados B, Casuscelli J, Clevert DA, Staehler M. Epidemiology and diagnostic assessment of small renal masses. Urologe A. 2018;57(3):274–9.
- Gummadi S, Eisenbrey JR, Lyshchik A. Contrast-enhanced ultrasonography in interventional oncology. Abdom Radiol (NY). 2018;43:3166–75.
- Ascenti G, Gaeta M, Magno C, Mazziotti S, Blandino A, Melloni D, et al. Contrast-enhanced second-harmonic sonography in the detection of pseudocapsule in renal cell carcinoma. AJR Am J Roentgenol. 2004;182(6): 1525–30.
- Van Oostenbrugge TJ, Runneboom W, Bekers E, Heidkamp J, Langenhuijsen JF, Veltien A, et al. MRI as a tool to assess surgical margins and pseudocapsule features directly following partial nephrectomy for small renal masses. Eur Radiol. 2019;29(2):509–16.
- 23. Rübenthaler J, Reimann R, Hristova P, Staehler M, Reiser M, Clevert DA. Parametric imaging of clear cell and papillary renal cell carcinoma using

contrast-enhanced ultrasound (CEUS). Clin Hemorheol Microcirc. 2015;63(2): 89–97.

- 24. Kazmierski B, Deurdulian C, Tchelepi H, Grant EG. Applications of contrastenhanced ultrasound in the kidney. Abdom Radiol. 2018;43(4):880–98.
- Sun D, Wei C, Li Y, Lu Q, Zhang W, Hu B. Contrast-enhanced ultrasonography with quantitative analysis allows differentiation of renal tumor Histotypes. Sci Rep. 2016;6:35081.
- Li CX, Lu Q, Huang BJ, Xue LY, Yan LX, Zheng FY, et al. Quantitative evaluation of contrast-enhanced ultrasound for differentiation of renal cell carcinoma subtypes and angiomyolipoma. Eur J Radiol. 2016;85(4):795–802.
- Xu ZF, Xu HX, Xie XY, Liu GJ, Zheng YL, Liang JY, et al. Renal cell carcinoma: real-time contrast-enhanced ultrasound findings. Abdom Imaging. 2010; 35(6):750–6.
- King KG, Gulati M, Malhi H, Hwang D, Gill IS, Cheng PM, et al. Quantitative assessment of solid renal masses by contrast-enhanced ultrasound with time-intensity curves: how we do it. Abdom Imaging. 2015;40(7):2461–71.
- Lu Q, Xue LY, Huang BJ, Wang WP, Li CX. Histotype differentiation of hypoechoic renal tumors on CEUS: usefulness of enhancement homogeneity and intensity. Abdom Imaging. 2015;40(6):1675–83.

Publisher's Note

Springer Nature remains neutral with regard to jurisdictional claims in published maps and institutional affiliations.

Ready to submit your research? Choose BMC and benefit from:

- fast, convenient online submission
- · thorough peer review by experienced researchers in your field
- rapid publication on acceptance
- support for research data, including large and complex data types
- gold Open Access which fosters wider collaboration and increased citations
- maximum visibility for your research: over 100M website views per year

At BMC, research is always in progress.

Learn more biomedcentral.com/submissions

